

Mononeuritis Multiplex Along with Vasculitis

Pramanik R¹, Das P²

A 35 year female presented to PMR OPD with severe tingling and electric shock like pain in her both legs for last fifteen days. On closed questioner she also gave the history of arthralgia and low grade fever for last few months. She took homeopathy medicines for her joint pain and pyrexia. She also complained about painful skin lesion on her feet and legs for last five days. (Figs 1 & 2).

On inspection in our OPD multiple discrete tender macula-papular rashes like vasculitis were noticed. On thorough examination we also picked up butterfly type malar rashes over face (Fig 3) and few oral ulcers. She was not suffering from any alopecia, discoid rashes, serositis, psychosis and convulsion.



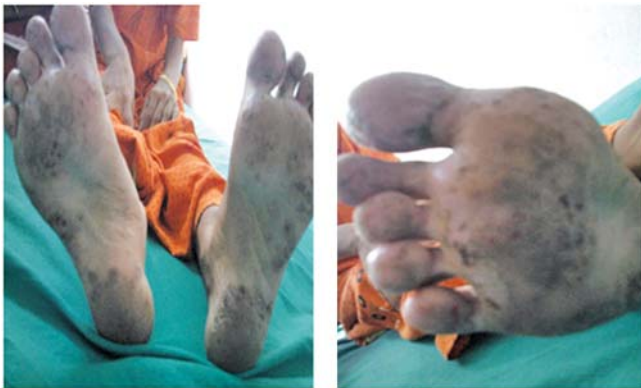

Fig 1

Fig 2



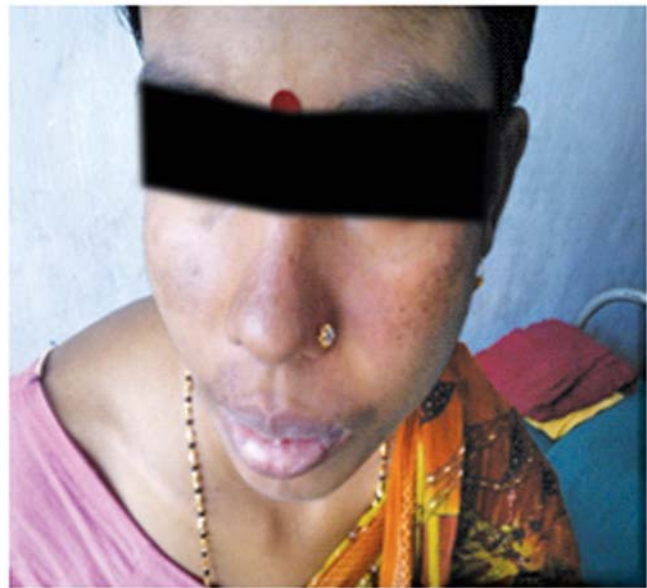

Fig 3

Author's affiliations:

1 MD, MRCP (UK), PMR, IPGMER, Kolkata, Associate Professor

2 MD, PMR, BMC, Burdwan, Associate Professor

Cite as :

Pramanik R, Das P. Mononeuritis multiplex along with vasculitis. *IJPMR* March 2014; Vol 25 (1): 30.